

Slide Seminar

Oral Pathology

Case 1

Female 50y

Swelling mandible



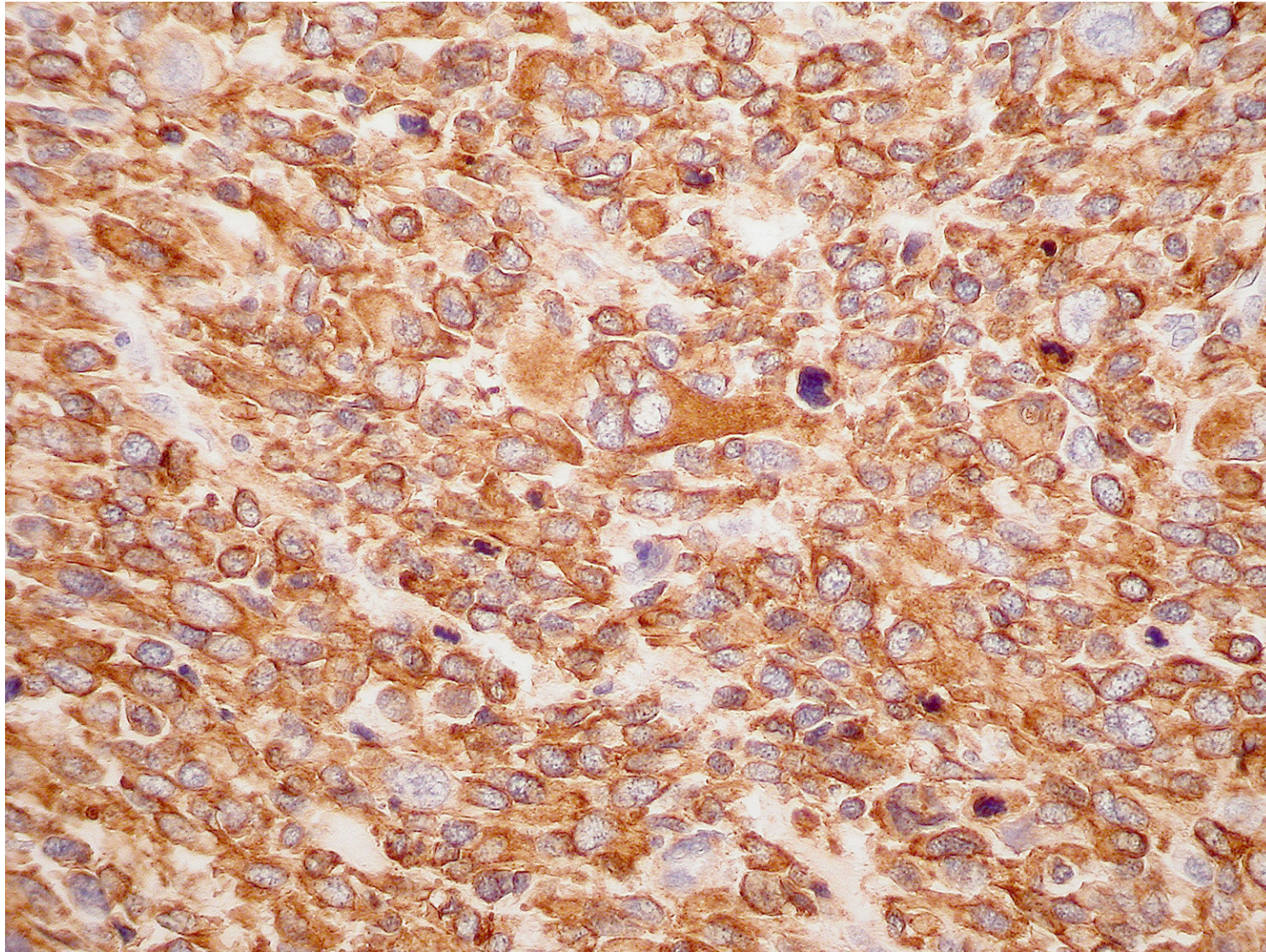

SMA



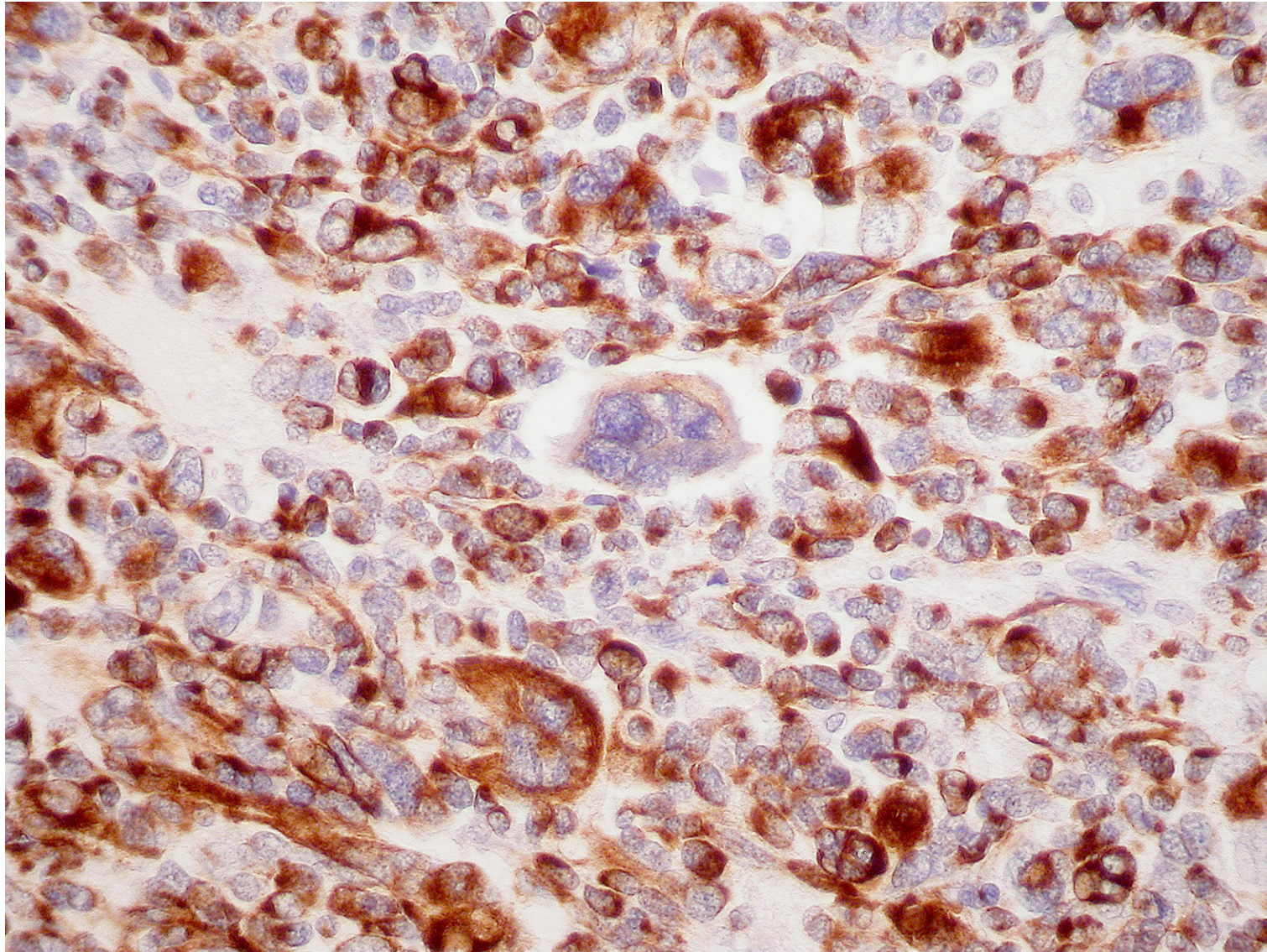

DESMIN



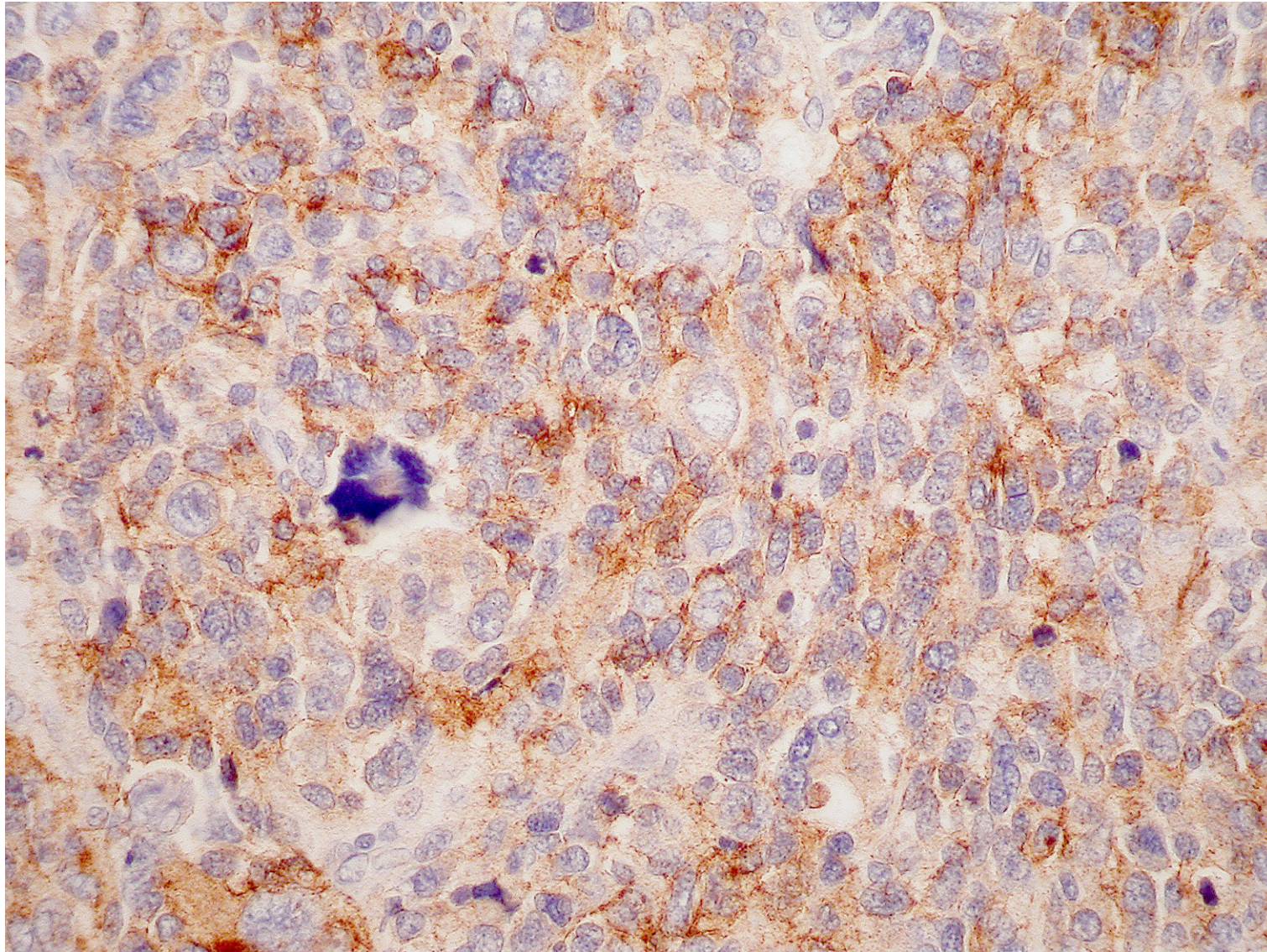

EMA



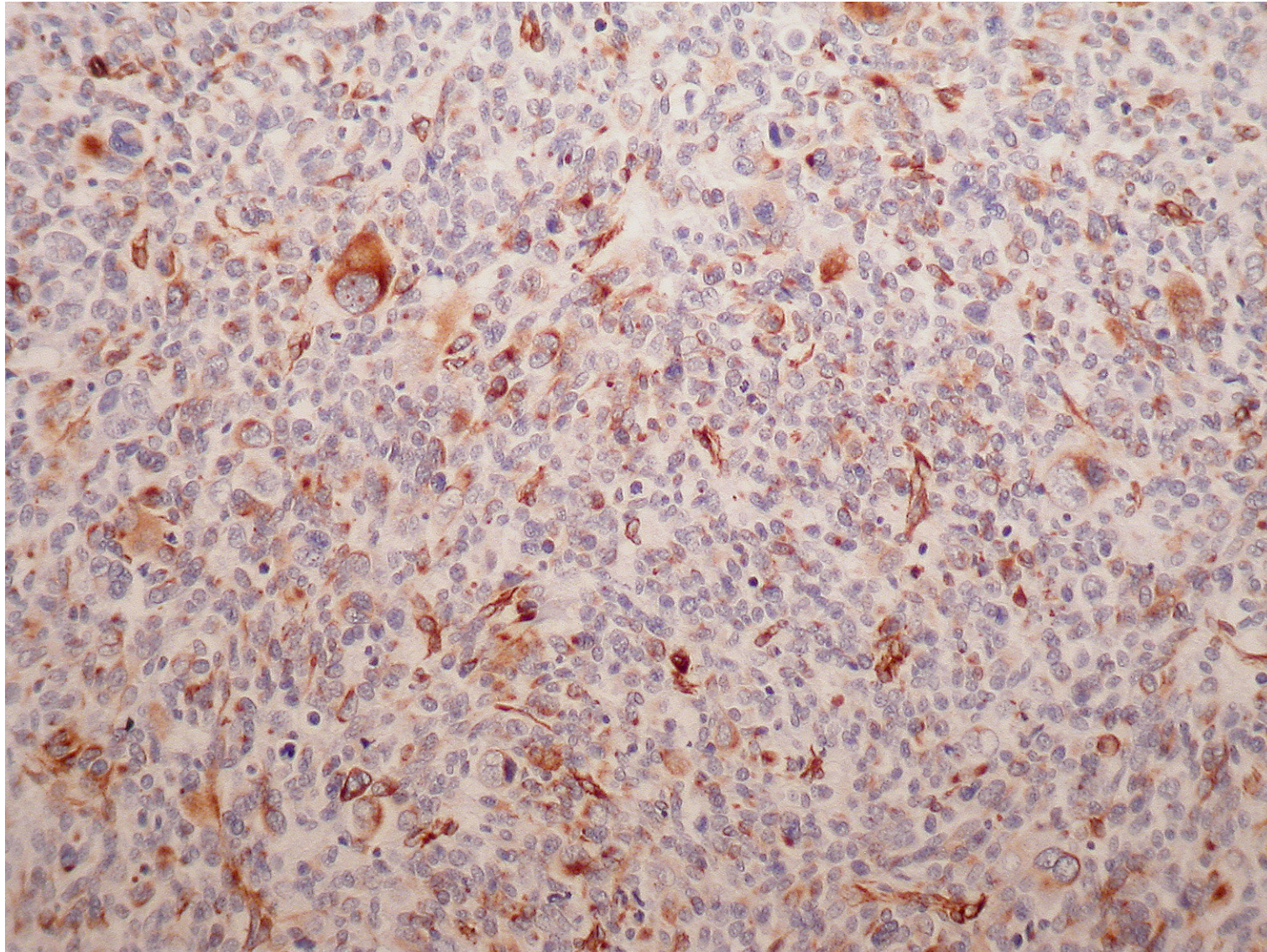

VIMENTIN